

Reason Pre-op CABG
Outcome Stenosis severe

Right

140

1.00



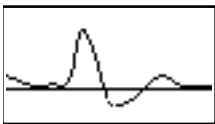

Good



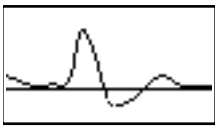

Good



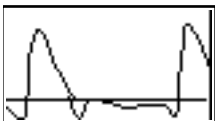

Good



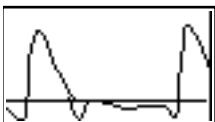

Good



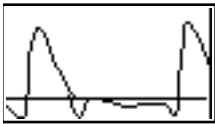

Good

170

1.21

Brachial

Common Femoral

High Thigh

Low Thigh

Popliteal

High Calf

Peroneal

Anterior Tibial

Posterior Tibial

Dorsalis Pedis

Toe Pressure

Post Exercise

Left

Good

Good

Good

Good

Good

150

1.07

Foot Flex

140

1.00

Notes

PRESSURES & WAVEFORMS ASSESSMENT (PERIPHERAL ASSESSMENT)

RIGHT:

Good triphasic and biphasic waveforms in right common femoral, posterior tibial, peroneal and anterior tibial arteries.

Severe stenosis identified in the popliteal artery with turbulent flow and velocity change from 61 - 150cm/s.

Assessed by Ranit Shail, MCVS

Printed on 25/07/2024 at 1:52 pm

Checked by

Please note, this is a technical report to be interpreted by a medical professional. If you are a patient reading the report and require further help, please discuss the report with the person who referred you for the examination.



Patient **Yvonne Houghton**
D.O.B. **14/11/1957**

NHS No **450 110 1679**
Patient Ref **AG20847**

LEFT:

Good triphasic and biphasic waveforms in left common femoral, popliteal, posterior tibial, peroneal and anterior tibial arteries.

Bilateral resting ABPIs are within normal limits, with no significant reduction in systolic ankle Doppler pressure observed following a one minute exercise challenge.

CONCLUSION: Evidence of significant right popliteal arterial disease identified from this assessment.

Assessed by **Ranit Shail, MCVS**

Printed on 25/07/2024 at 1:52 pm

Checked by _____

Please note, this is a technical report to be interpreted by a medical professional. If you are a patient reading the report and require further help, please discuss the report with the person who referred you for the examination.